



ISSN: 2456-2912

VET 2021; 6(2): 09-14

© 2021 VET

www.veterinarypaper.com

Received: 07-01-2021

Accepted: 10-02-2021

Kenechukwu Tobechukwu Onwuama

Department of Veterinary Anatomy, Faculty of Veterinary Medicine, University of Ilorin, Ilorin, Nigeria

Alhaji Zubair Jaji

Department of Veterinary Anatomy, Faculty of Veterinary Medicine, University of Ilorin, Ilorin, Nigeria

Sulaiman Olawoye Salami

Department of Veterinary Anatomy, Faculty of Veterinary Medicine, University of Ilorin, Ilorin, Nigeria

Esther Solomon Kigir

Department of Veterinary Anatomy, Faculty of Veterinary Medicine, University of Ilorin, Ilorin, Nigeria

Corresponding Author:

Kenechukwu Tobechukwu Onwuama

Department of Veterinary Anatomy, Faculty of Veterinary Medicine, University of Ilorin, Ilorin, Nigeria

Morphological studies on the axial skeleton of the African Lion (*Panthera leo*)

Kenechukwu Tobechukwu Onwuama, Alhaji Zubair Jaji, Sulaiman Olawoye Salami and Esther Solomon Kigir

Abstract

The African lion (*Panthera leo*) is the largest carnivore. Despite being the best studied mammalian species in African ecosystem, there still exist a dearth of information on the morphology of its skeletal components, which is vital for diagnoses of bone diseases and archeological study. To this end, this study was aimed at documenting the morphological features and number of the bones making up its axial skeleton. It was conducted using two (2) lions that were obtained at different times after post mortem examinations of their carcasses at the Department of Veterinary Pathology, University of Ilorin, Nigeria. Bone preparation was achieved via cold water maceration after proper defleshing. The Skull presented an elongated structure consisting of flat paired and unpaired cranial and facial bones accompanied with processes and foramina. The orbital margin was incomplete as the supraorbital foramen was absent with prominent orbital processes of the frontal and malar bone. The paired nasal bones formed the straight dorsum of the nasal cavity entirely such that it articulated ventro-cranially and ventro-caudally with the premaxilla and maxilla respectively. The Vertebral segments with a formula C7 T13 L7 S3 C20-21, presented a butterfly shaped wing of Atlas with a small foramen associated with the transverse foramen; cranially directed transverse process of the lumbar with the 7th making a 90-degree curve; semi fused transverse process and unfused spinous processes of the sacrum. The average total number of bones making up the axial skeleton was accounted to be 85. In conclusion, this study has provided a baseline data for further biological, archaeological and comparative anatomical studies.

Keywords: African Lion, atlas, bone, gross anatomy, skeleton

1. Introduction

The African lion (*Panthera leo*) is a representative of the family Felidae of the order Carnivora and suborder Feliformia ^[1]. It is closely related to the leopard, tiger and jaguar which are members of the same genus Panthera ^[2]. It is the largest carnivore and best studied mammalian species in African ecosystem ^[3, 4, 5] having been in existence for almost 3 million years in Laetoli, Tanzania ^[6].

The African Lion (*Panthera leo*) has cultural significance in entertainment; national flag symbols and literatures because of its recognition in Human culture ^[7, 8]. Lions have been kept in exhibition since the time of the Roman Empire and have been kept in zoos worldwide since the late 18th century ^[9].

Its characteristics, significance and behaviour further increases its interests in scientific investigations with anatomy not excluded; which exposes adaptive features of this species. To this end, this study on the axial skeleton was conducted to investigate other specific gross features and number of bones making up this region of the animal skeleton. It also serves to enhance better understanding of its features when comparing with other species of felidae.

2. Materials and Methods

Two adult African lions (*Panthera leo*) weighing 173kg and 112kg were obtained as post-mortem carcasses at different periods from the Department of Veterinary Pathology, University of Ilorin and transported to the Department of Veterinary Anatomy gross laboratory, University of Ilorin, Nigeria for bone preparation as museum specimens. They were carefully de-fleshed using sharp knife and scalpel blade to remove the skin and tease out

muscle leaving the bones with minimal soft tissue attachment before being transferred to a large container of cold water at room temperature enough to submerge the bones. The container was then covered airtight and placed under shade throughout the period of maceration with a change of water regularly. After completion, the water was drained, the bones recovered and sun dried. Photographs of bones recovered were taken individually. They were also articulated using glue while noting the bones that constituted each segment of the vertebral column. The procurement of specimen carcass and experiments conformed to the European Convention for the protection of Vertebrate animals used for scientific purposes (Council of Europe No. 123, Strasbourg 1985). The experimental protocols described were approved by the Ethics review committee for Animal experimentation of University of Ilorin, Ilorin, Nigeria.

3. Results

The axial skeleton comprised the skull (made up of small flat paired and unpaired bones joined together) and the vertebral column (Cervical vertebrae, Thoracic vertebrae, lumbar vertebrae, sacral vertebrae and caudal vertebrae) which gave a formula of C7 T13 L7 S3 C20-21. They exhibited general and peculiar features similar to and different from other domestic animals studied. The average number of bones of the axial skeleton was established to be an average of 85.

Table 1: Number of bones of the Axial Skeleton of the Lion (*Panthero leo*)

Bones	Number
Skull	1
Mandible	1
Sternum	6
Ribs	26 (13 pairs)
Cervical vertebra	7
Thoracic vertebra	13
Lumbar vertebra	7
Sacral vertebra	3
Caudal vertebra	20-22
Total average:	84 – 86 (av. 85)

3.1 The Skull

The Skull comprised of flat bones joined together by sutures. It presented an elongated structure consisting of cranial and facial bones (fig. 3). Dorsocaudally, it presented an occipital bone that continued cranially with the parietal bones. It formed a crest medially that eventually ends as a spine (fig. 1). The crest of the parietals extended caudally to join that of the occipital forming the external occipital protuberance (fig. 1). There was no obvious suture separating the occipital from parietal bone. The occipital bone extended on the caudal surface to present squamous and lateral parts. The squamous part bounded the large foramen magnum dorsally presenting a medial crest (that terminated 3c.m above the foramen magnum) and a lateral crest that continued with the temporal bone. Each lateral side presented a condyle and a paramastoid process (attaching cranioventrally with tympanic bulla). These two components were separated by a wide, shallow condyloid fossa and placed lateral to the foramen magnum. The parietal bone articulated rostrally with the frontal bone (via the parietofrontal suture) which presented a somewhat butterfly shape. The frontal bone presented dorsolaterally the zygomatic process of the frontal bone. It articulated rostrally with the nasal, maxilla and lacrimal bones on either side. The nasal bones joined by the internasal suture formed the roof of

the nasal cavity and articulated laterally with the maxilla and rostroventrally with the premaxilla which extended rostrally to house the incisors in its ventral alveoli.

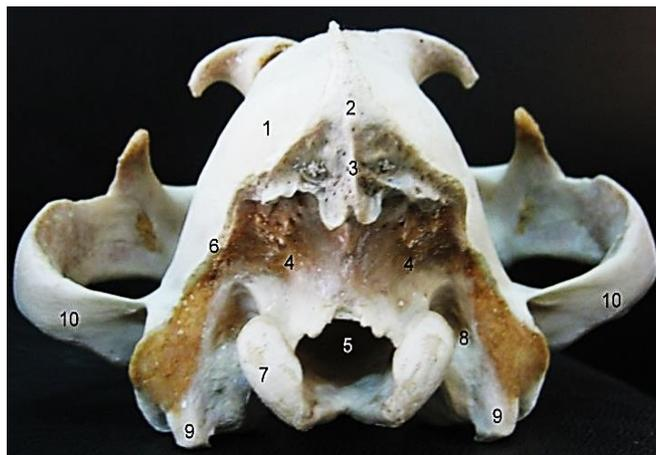

Fig 1: Lion Skull, caudal view. 1, Parietal; 2, External occipital protuberance; 3, Median crest; 4, squamous occipital; 5, Foramen magnum; 6, Lateral crest; 7, Occipital condyle; 8, Condyloid fossa; 9, Paramastoid process; 10, Zygomatic process of temporal.

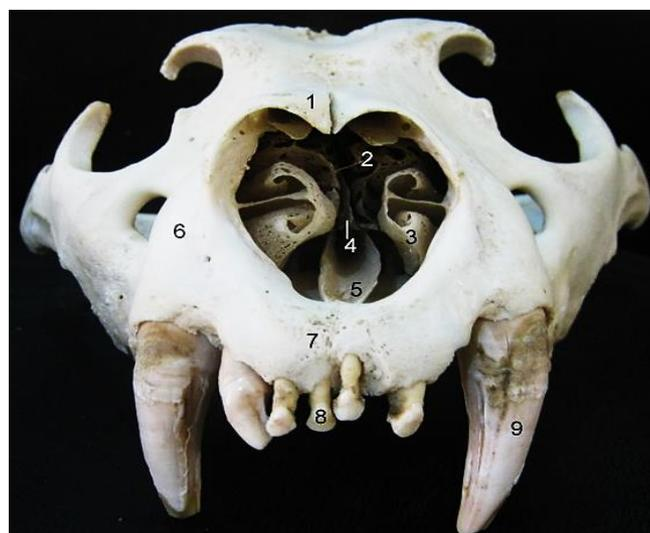

Fig 2: Lion Skull, cranial view. 1, Nasal; 2, dorsal turbinate; 3, Ventral turbinate; 4, Nasal septum; 5, Vomer; 6, Maxilla; 7, Premaxilla; 8, Incisors; 9, Canine tooth.

The maxilla occupied the rostro-lateral aspect of the skull. Its dorsal border met with the nasal bones, the caudal border met with the lacrimal and malar bones while its ventral border presented alveoli for housing the canine, premolar and molar teeth of the upper jaw. Close to its caudal border, the maxilla presented a large infraorbital foramen. The lacrimal bone presented a small triangular process and a lacrimal foramen on its orbital surface. Cranially, the nasal cavity presented perforated bony structure known as turbinate bone or nasal concha laterally with the perpendicular plate of ethmoid seen dividing the cavity into two equal halves. The floor of the cavity was occupied by the vomer medially and palatine bone laterally.

On the lateral view, the malar bone articulated with the maxilla rostrally. It extended caudo dorsally and caudo ventrally to form the frontal and temporal processes respectively. The frontal process forms an incomplete orbital margin while the temporal process meets with the zygomatic process of the temporal bone to form the Zygomatic arch. The squamous part of the temporal bone articulated with the

ventral border of the parietal, continued the occipital crest to form the mastoid process before detaching laterally its zygomatic process. On close examination of the orbital wall cranial to the squamous temporal, the following foramina were observed on the orbital wing of sphenoid namely: ethmoid foramen (dorsal), optic foramen (middle), and orbital foramen (ventral). On the perpendicular part of the palatine were the large and caudal sphenopalatine foramen, the caudal palatine foramen and more rostral maxillary foramen.

Ventrally, the skull presented at its cranial part the basilar part of the occipital bone which continued medially with the basisphenoid and presphenoid. The petrous part of the temporal bone lodged laterally having a large tympanic bulla, small muscular process with no visible styloid process. Between the bulla and the basisphenoid cranially were two foramina the small hypoglossal foramen and large jugular foramen. The external acoustic meatus and foramen lacerum were located lateral and ventral to the tympanic bulla respectively. Lateral to the basisphenoid presented the alar foramen. The pterygoid bone anchored ventrally from the wing of sphenoid to end in a process and a hamulus. Rostral to the presphenoid, the vomer projected into the nasal cavity while the palatine (horizontal part) having the palatine foramen greatly reduced the size of the posterior choanae. The palatine process of the maxilla extended rostrally from the palatine to the incisors while creating an opening, the palatine fissure.

The Mandible (Fig. 5) presented a mandibular symphysis rostro-medially that joins each mandibular half forming the body of the mandible that anchored the lower canine and incisor teeth. It also presented the horizontal ramus which anchored the premolar and molar dorsally with the mental foramen visible laterally. The vertical ramus formed a deep masseteric fossa laterally and continued caudally to form the coronoid process dorsally, the mandibular condyle at the middle and the angular process ventrally. Rostral to the middle of the mandibular condyle and angular process on the medial aspect presented the mandibular foramen.

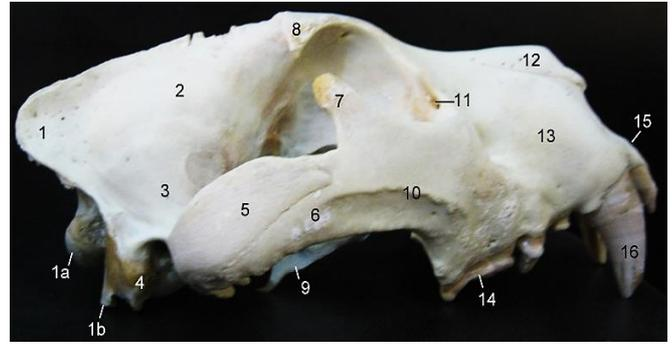

Fig 3: Lion Skull, lateral view. 1, Occipital; 2, Parietal; 3, Temporal; 4, Mastoid process; 5, Zygomatic process of temporal; 6, Temporal process of malar; 7, Orbital process of malar; 8, Orbital process of Frontal; 9, Pterygoid; 10, Facial crest; 11, Lacrimal foramen; 12, Nasal bone; 13, Maxilla; 14, Molars; 15, Premaxilla; 16, Canine.

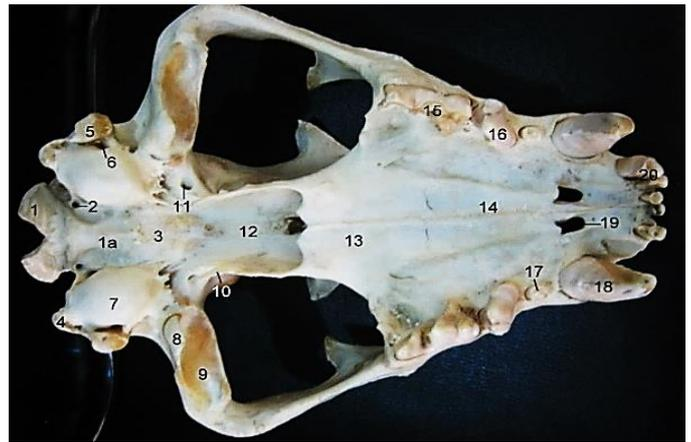

Fig 4: Lion skull, ventral view. 1, Occipital condyle; 1a, Basilar part of occipital; 2, Hypoglossal foramen; 3, Basisphenoid; 4, Paramastoid process; 5, Mastoid process; 6, Mastoid foramen; 7, Tympanic bulla; 8, Retroarticular process; 9, Articular surface for mandible; 10, Hamulus of Pterygoid; 11, Alar foramen; 12, Presphenoid; 13, Palatine; 14, Palatine process of Maxilla; 15, 16, Molars; 17, Premolar; 18, Canine; 19, Palatine fissure; 20, Incisors.



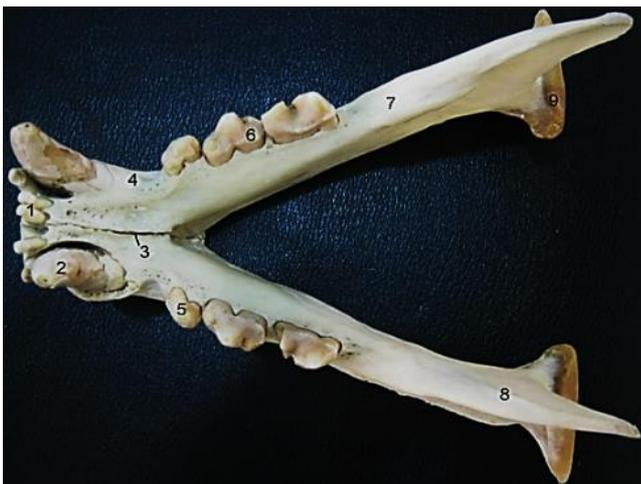

Fig 5: Lion mandible (dorsal and lateral views) 1, Incisors; 3, Mandibular symphysis; 4, Inter-alveolar space; 4a, Body; 5, Premolar; 6, Molar; 7, Horizontal ramus; 8, coronoid process; 9, Condylod process; 10, Mental foramen; 11, Deep Masseteric fossa; 12, Angular process.



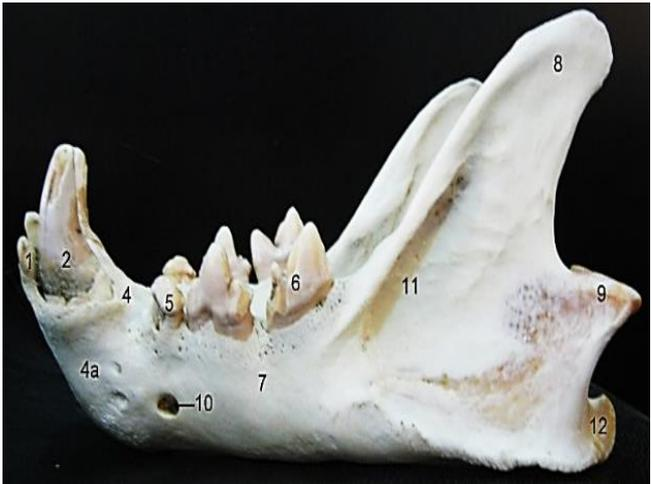

3.2 The Vertebral Column

The Vertebral column consisted of 7 cervical vertebrae, 13 thoracic vertebrae, 7 lumbar vertebrae, 3 sacral vertebrae and 20-21 caudal vertebrae.

The Typical cervical vertebrae (3rd -7th) presented a body and an arch which enclosed a vertebral foramen. Emerging from the arch were the spinous process dorsally, the transverse

processes laterally, the articular processes with the facet cranially and caudally. On the transverse process, close to the body presented transverse foramen. The 4th to 6th cervical vertebrae had in addition to the above features a ventral process while the 7th cervical had no transverse foramen.

The Atlas presented a modified transverse process, the butterfly shaped wings which formed a depression (the

Atlanta fossa) and housed the transverse foramen on its ventral view. A small foramen was also seen associated with the transverse foramen which led to a canal that opened on the caudal border of the wings. The alar notch and lateral vertebral foramen were seen on the dorsal surface.

The Axis presented an odontoid process that projected cranially from the body medial to the cranial articular facets. Its prominent feature was the large spinous process with a crest that hangs (but not completely) over the odontoid process.

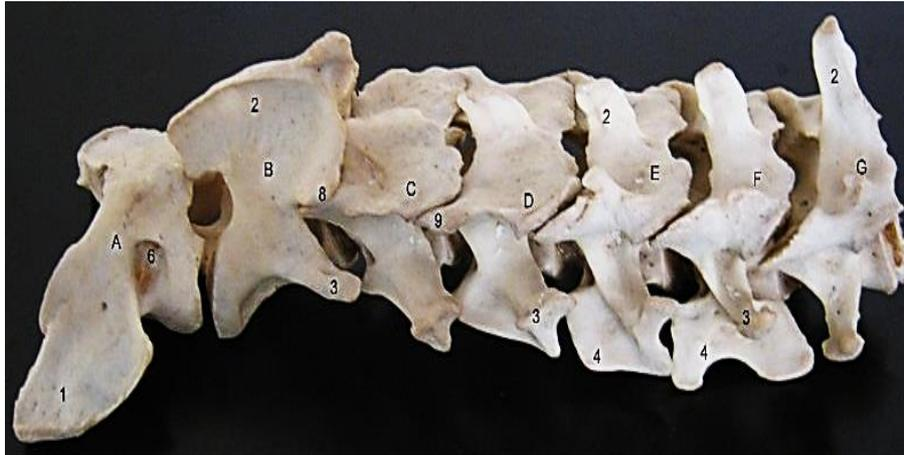

Fig 6: Lion Cervical vertebrae, Dorsolateral view. A-G, First to Seventh cervical vertebrae; 1, Wing of Atlas; 2, Spinous process; 3, Transverse process; 4, Ventral plates; 6, Transverse process; 8, Caudal articular process; 9, Cranial articular process.

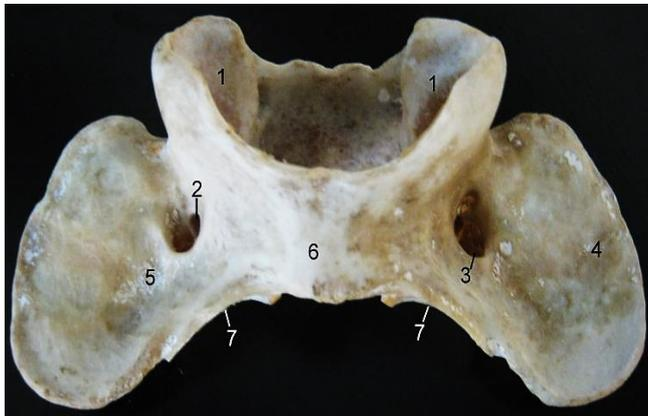

Fig 7: Lion Atlas, Ventral view. 1, Cranial articular facet; 2, Small foramen; 3, Transverse foramen; 4, Wing; 5, Atlanta fossa; 6, Ventral arch; 7, Caudal articular facet.



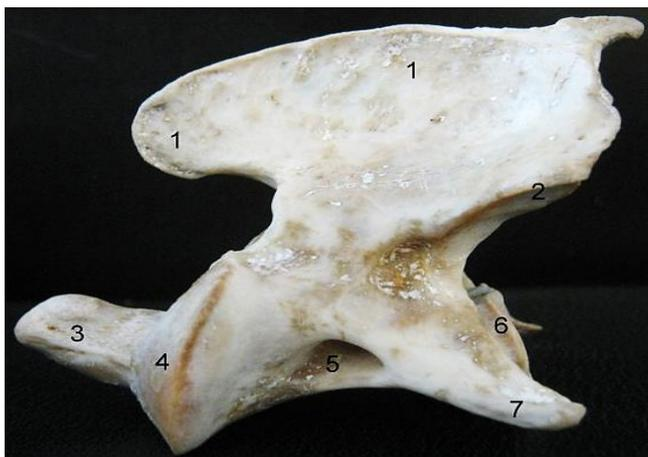

Fig 8: Lion Axis, Lateral view. 1, Spinous process; 2, Caudal articular facet; 3, Odontoid process; 4, Cranial articular facet; 5, Transverse foramen; 6, Caudal articular facet; 7, Transverse process.

The Thoracic vertebrae presented a prominent long spinous process that reduced in length caudally and inclined obliquely from the 7th. It also presented short transverse processes that lacked transverse foramina. The bodies of each vertebra

presented costal facets cranially and caudally for articulation with the head of rib. The transverse processes of the 1st to 11th presented costal facets on their lateral borders for articulation with the tubercle of the ribs. The 13th thoracic vertebrae presented a mammillary process on the cranial articular process, the shortest spinous process and lacked a caudal costal facet. The lumbar vertebrae presented prominently, long transverse processes that increased and curved cranially from the 2nd to the 7th. The 7th lumbar's transverse process specifically made a 90° curve while that of the 1st didn't curve at all. Accessory process was seen lateral to the caudal articular processes of the 1st to 4th but was rudimentary on the 5th to 7th lumbar vertebrae.

The sacrum presented 3 fused bones. The first one presented cranial articular processes (with facets for articulation with the 7th lumbar vertebra) and wings laterally (with an auricular surface for articulation with the pelvis). The transverse process of the second and third were fused but distinguishable. While the second was broad with a convex lateral border, that of the third was slender and curved backwards. Only 2 dorsal and ventral sacral foramina were visible on each side. Despite the fusion, the spinous processes were easily identified and not fused.

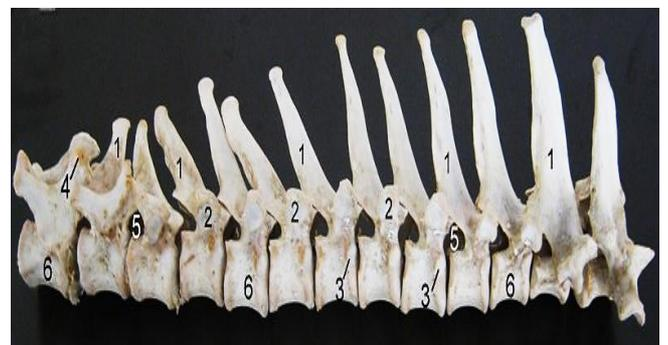

Fig 9: Lion thoracic vertebrae (Lateral view). 1, Spinous process; 2, Transverse costal facet; 3, cranial costal facet; 4, Mammillary process; 5, Intervertebral foramen; 6, Body

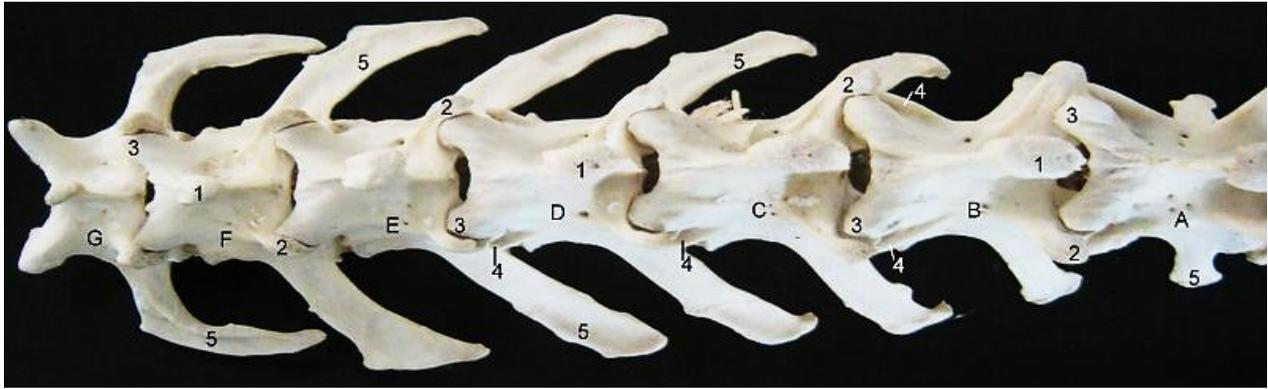

Fig 10: Lion Lumbar vertebrae (Dorsal view). A-G, 1st to 7th lumbar vertebrae; 1, Spinous process; 2, Cranial articular process; 3, Caudal articular process; 4, Accessory process; 5, Transverse process.

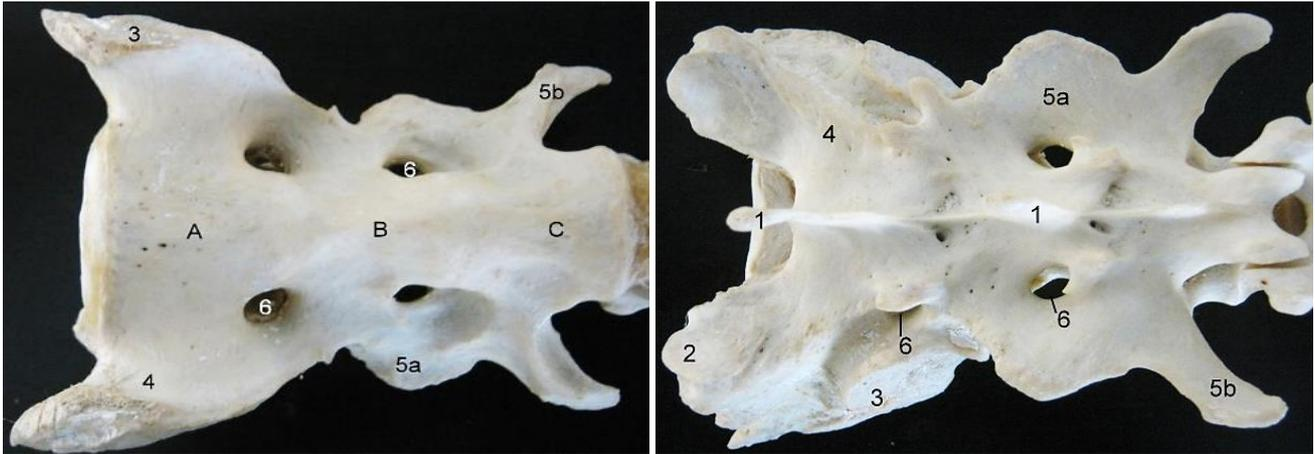

Fig 11: Lion sacrum. A-C, Sacral vertebrae; 1, Spinous process; 2, Cranial articular process with facet; 3, Auricular surface; 4, Wing of sacrum; 5a, 5b, Transverse process; 6, Dorsal and ventral sacral foramen

The caudal vertebrae presented three different parts of varying shapes and sizes craniocaudally. The spinous process was absent in all the caudal vertebrae. Transverse, cranial and caudal articular processes were present in the cranial parts, rudimentary in the middle (forming haemal arches) and absent in the caudal parts of the vertebrae.

3.3 The Thorax

The ribs formed the skeleton of the lateral thoracic wall; which presented a dorsal bony and ventral cartilaginous part; the costal cartilage. The proximal extremity of each rib presented a head, neck, and a tubercle which articulated with

the corresponding thoracic vertebrae. The body curved downwards forming an angle with a small depression along the curved surface called costal groove. On its medial surface the costal cartilage articulated with the sternum. The distal end of the body articulated with the costal cartilage forming the costochondral junction.

The sternum presented a somewhat fused structure with bones separated by cartilage. The bones known as sternabrae were 7 in number. The 1st sternebra presented a triangular shaped pointed cranial end with a straight caudal part looking like the 2nd to 6th. The 7th was rod shaped ending with a xyphoid process.





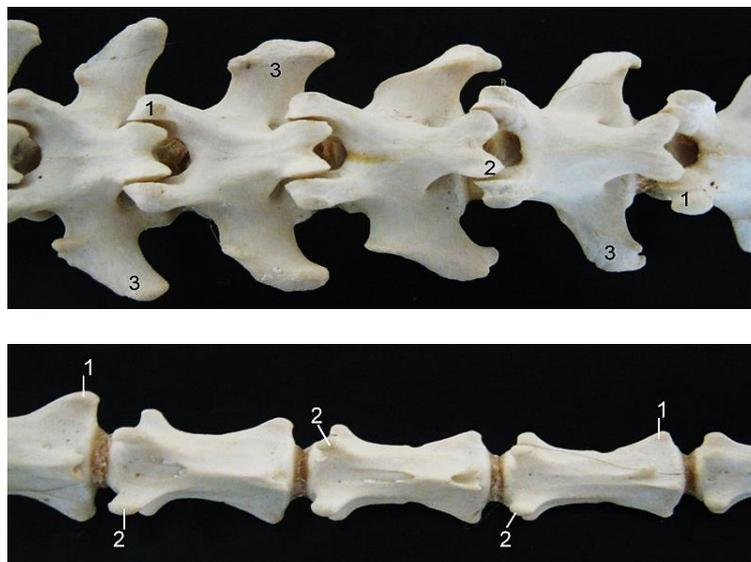

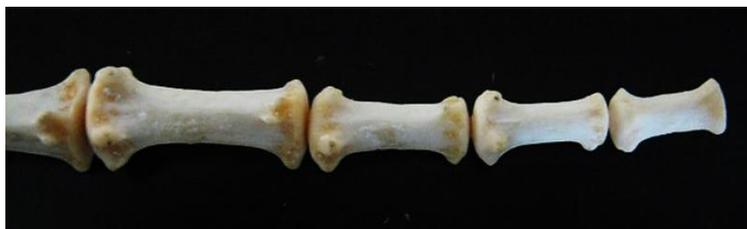

Fig 2.7 Lion caudal vertebrae (dorsal views of cranial, middle and caudal parts). 1, Cranial articular process; 2, Caudal articular process; 3, transverse process; 1, rudimentary transverse process; 2, rudimentary cranial articular processes.

4. Discussion

The elongated structure of the skull with flat paired and unpaired cranial and facial bones adopts similar presentation to most animals especially the cat and dog. However, salient differences were observed. The paired nasal bones formed the straight dorsum of the nasal cavity entirely such that it articulated ventro-cranially and ventro-caudally with the premaxilla and maxilla respectively. This is similar to the cat^[10] with its nasal bone curving dorso-cranially. The dog's nasal bone articulates laterally with the premaxilla and maxilla^[11]. The prominent median crest of the occipital bone and its termination about 3cm above the foramen magnum presents another significant difference when compared to the dog and cat^[12]. The incomplete margin of the orbit and absence of supraorbital foramen were similar to that of the cat, dog and pig though the supraorbital groove is present in the pig^[13].

The Vertebral formula C7 T13 L7 S3 C20-21 was typical of the feline and canine family only with the exception of the caudal vertebrae which is variable in number^[14]. The Atlas with its butterfly shaped wings presented similar structure to that seen in the dog and cat with the exception of small foramen associated with the transverse foramen. The spinous process of its axis does not project completely over the odontoid process as seen in the dog^[15]. The arrangement of the thoracic vertebrae such that the spinous processes reduce in height from the 2nd to 13th gives the saddle-like structure of the lion's dorsum. The cranially directed orientation of the lumbar vertebra's transverse processes was seen to be similar to the cat and dog while in other species like the Ox, horse and pig, they were placed horizontally^[13]. The 90-degree angle curve of the 7th was only similar to the cat^[10]. Though the number of fused bones of the sacrum are similar to the cat and dog, its semi fused but distinguishable transverse processes and non-fused distinct spinous processes were peculiar features different from that of the dog which presents completely fused processes^[14]. The presentations of the caudal vertebra, thorax and sternum was similar to that of the cat and dog^[15].

5. Conclusion

This study presented the numerical and morphological information on bones of the Lion's axial skeleton highlighting specific features, similarities and differences from other feline and canine species.

6. Acknowledgement

The authors wish to acknowledge the technologists and academic staff of Department of Veterinary Pathology, Faculty of Veterinary Anatomy, University of Ilorin, Nigeria, for their assistance in acquiring the carcass and in the bone preparation process.

7. References

1. Wozencraft WC. "Panthera leo" In Wilson, D.E., Reeder, D.M (eds.). Mammal Species of the World: A Taxonomic and Geographic Reference 3rd edition Johns Hopkins University Press 2005, 546.
2. Tseng ZJ, Wang X, Slater GJ, Takeuchi GT, Li Q, Liu J *et al.* "Himalayan fossils of oldest known pantherine establish ancient origin of big cats". Proceedings of the Royal Society B: Biological Sciences 2014;281:(1774).
3. Bygott JD, Bertram BCR, Handy JP. Male lions in large coalitions gain reproductive advantages. Nature 1979;282(20-27):839-841.
4. Packer C, Hilborn R, Mosser A, Kissui B, Borner M, Hopcraft G. Ecological change, group territoriality and non-linear population dynamics in Serengeti lions. Science 2005;307:390-393.
5. Schaller GB. The Serengeti Lion; study of predator-prey relations. University of Chicago press 2009, 28-30.
6. Werdelin L, Harrison T, Deghani R. Paleontology and Geology of Laetoli: Human Evolution in Context Vertebrate Paleobiology and Paleoanthropology. Lars werdelin publikationer ny naturhistoriska riksmuseet. Springer: Netherlands 2011, 189-232.
7. Hogarth C, Butler N. "Animal symbolism (Africa)" In Walter, M.N. (ed.) Shamanism: An encyclopedia of World beliefs, practices and culture 2004;1:3-6.
8. Pinch G. "Lion" Egyptian mythology A to Z. Infobase publishing 2004, 63.
9. Guggisberg CAW. Wild Cats of the World. New York: Taplinger Publishing 1975, 138-179.
10. Sebastiani AM, Fishbeck DW. Mammalian Anatomy: The Cat. Morton Publishing Company. Colorado, U.S.A. 2006, 6-27.
11. Adams DR. Canine anatomy: A systemic study. Iowa state Press. U.S.A 2004, 113-124.
12. Dyce KM, Sack WO, Wensing CJG. Text book of Veterinary Anatomy. Saunders Elseviers, St. Lois Missouri. U.S.A. 4th edition 2010, 407-414.
13. Adams B, Crabtree P. Comparative Osteology: A laboratory and Field Guide of common North American Animals. Academic press. Oxford, U.K. 2012, 156-214.
14. König HE, Liebich H. Veterinary Anatomy of Domestic mammals: Textbook and colour Atlas. Schattauer, Stuttgart, Germany 2004, 27-90.
15. Evans HE, De-lahunta A. Miller's Anatomy of the Dog. Elsevier Saunders. U.S.A 2013, 85-126.